Radius & ulna & elbow joint lateral view

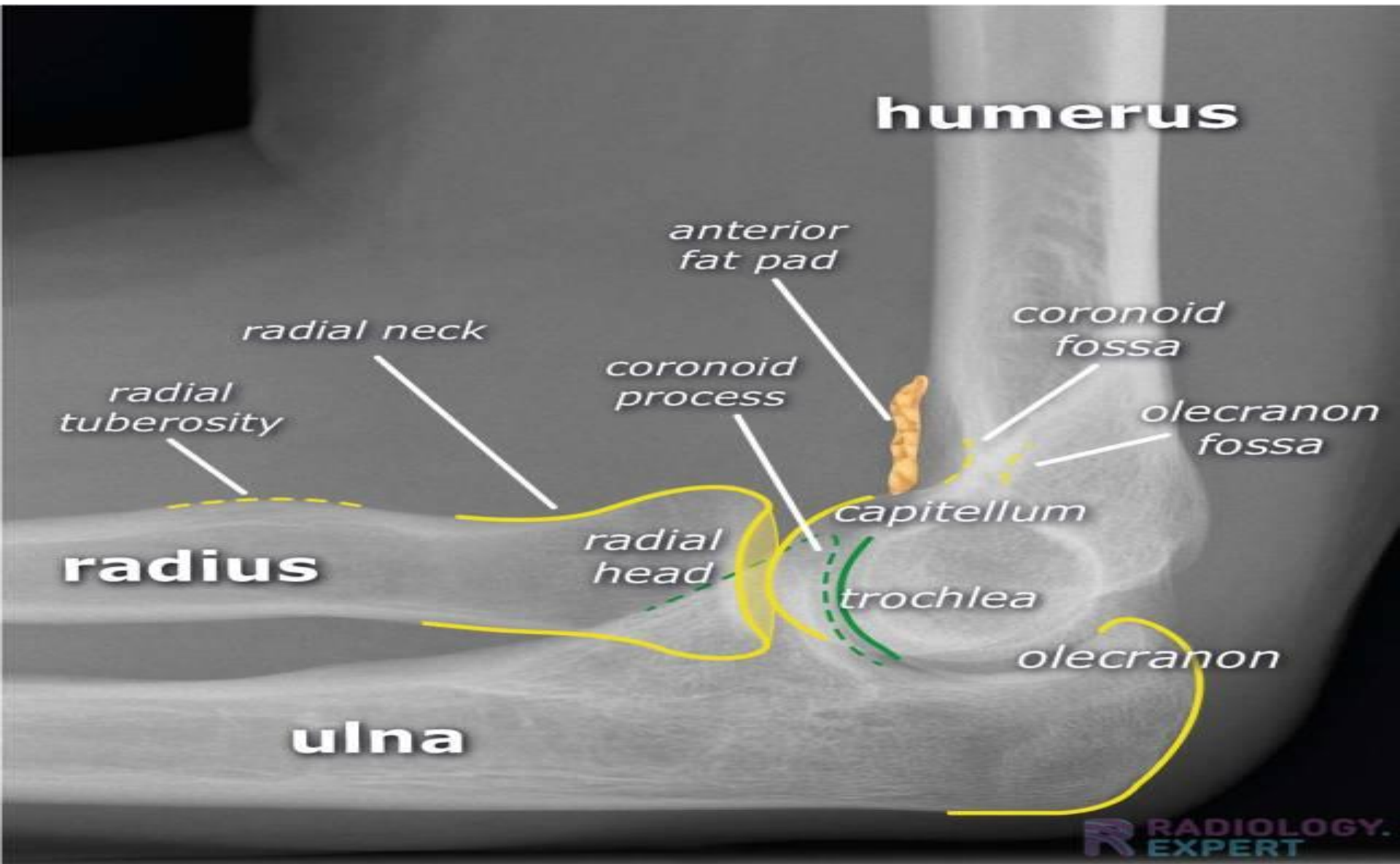

AP VIEW



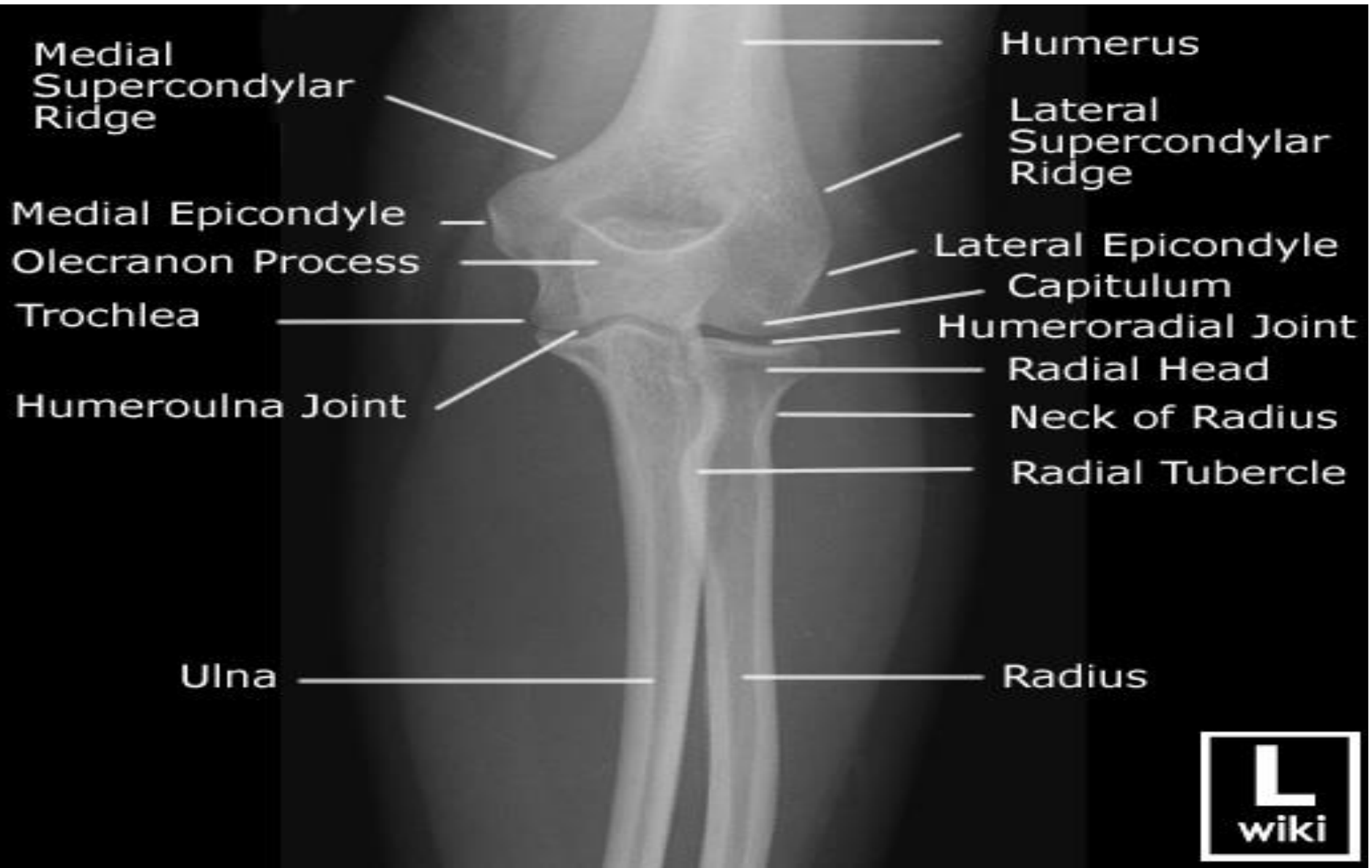

Radius & ulna

AP & LAT



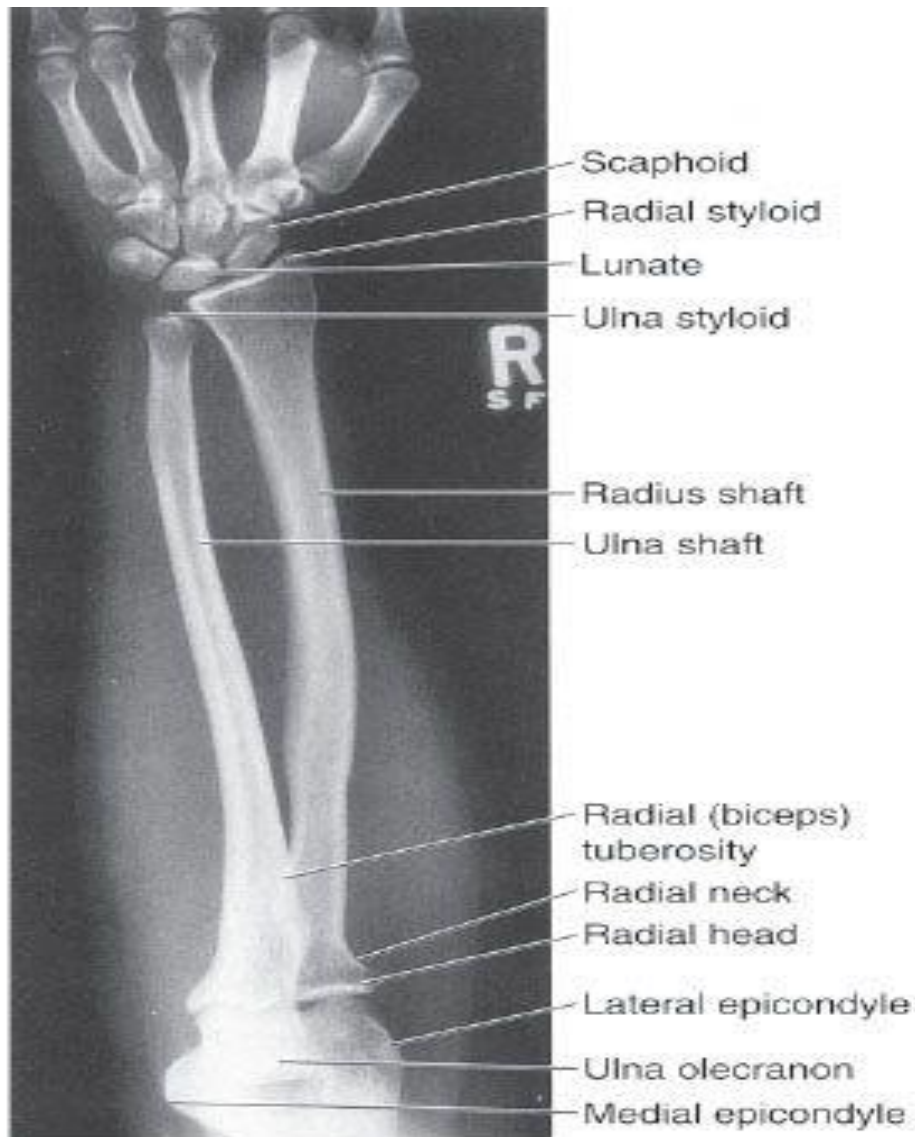

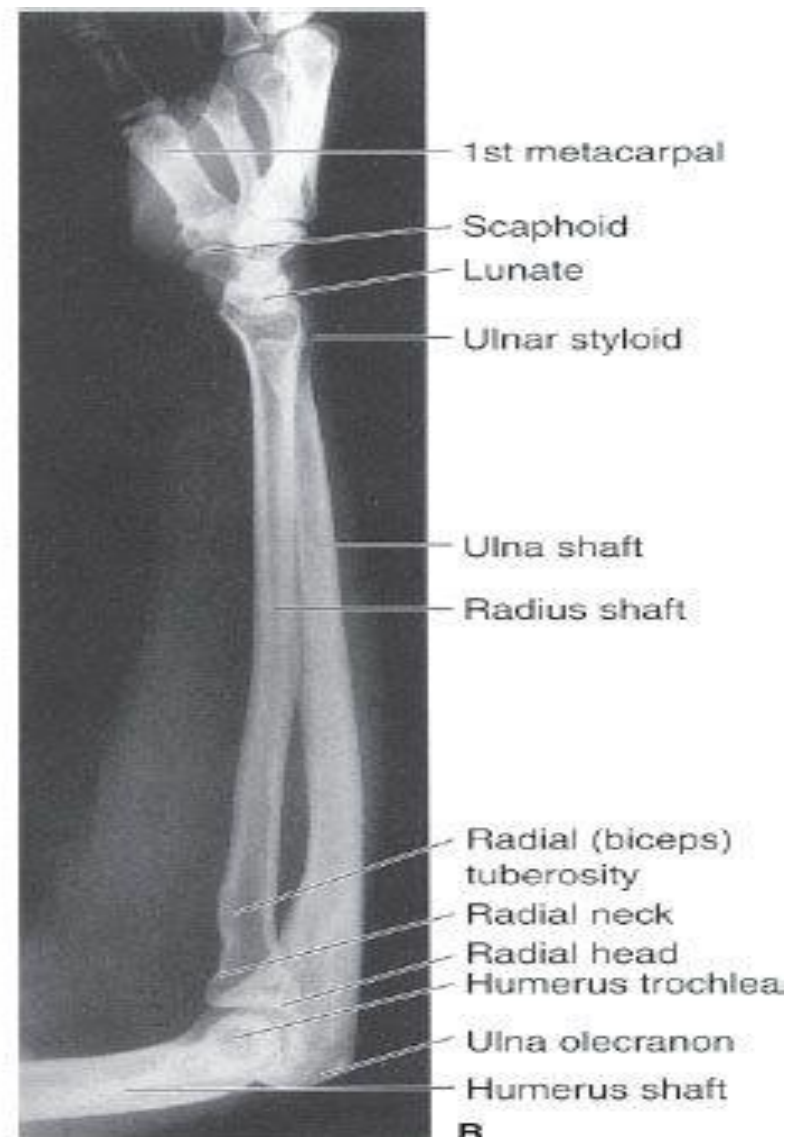

CT DISTAL RADIUS & ULNA



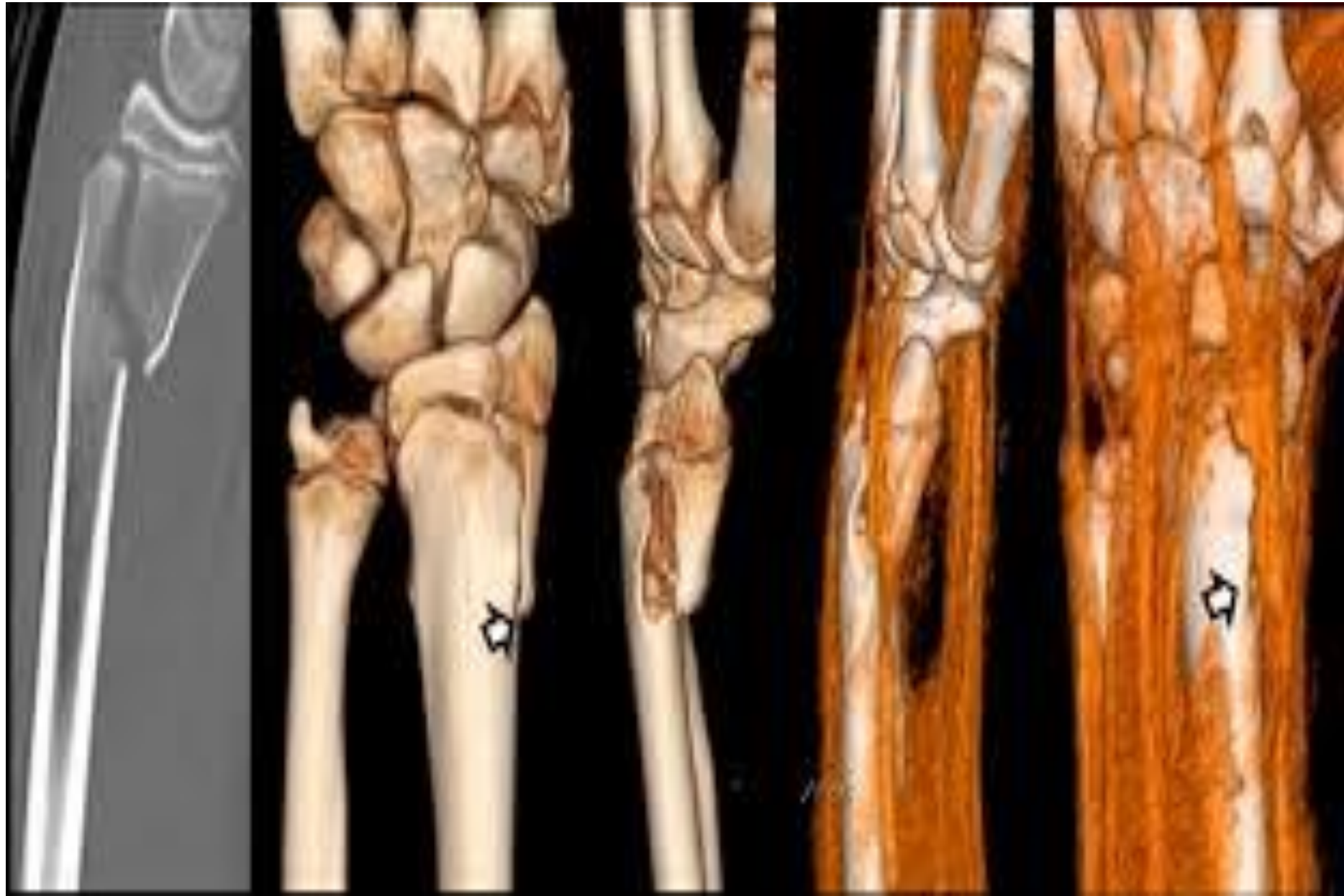

CT DISTAL RADIUS & ULNA



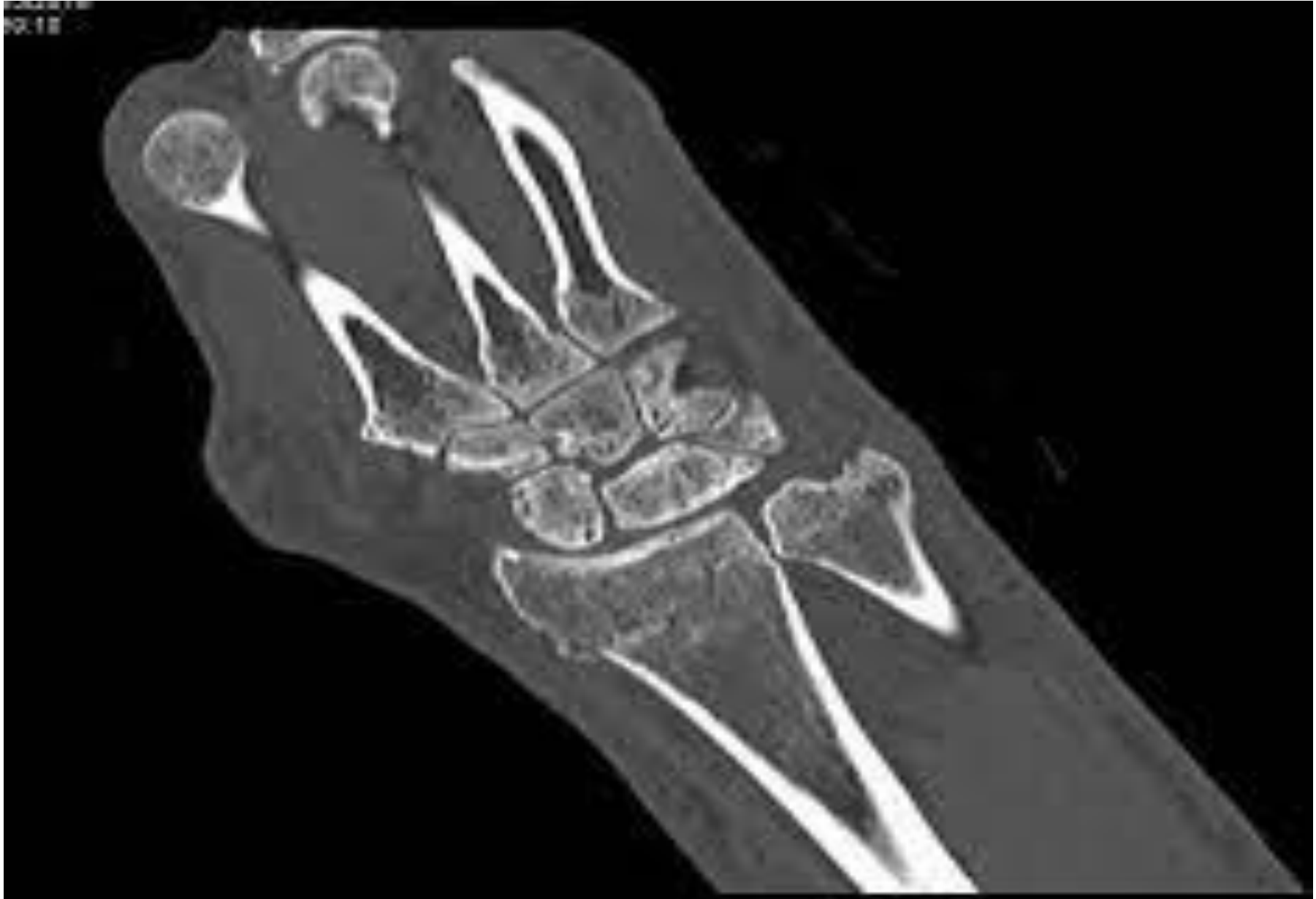

MRI ELBOW JOINT



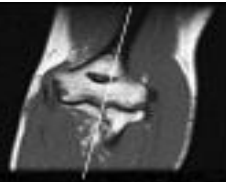

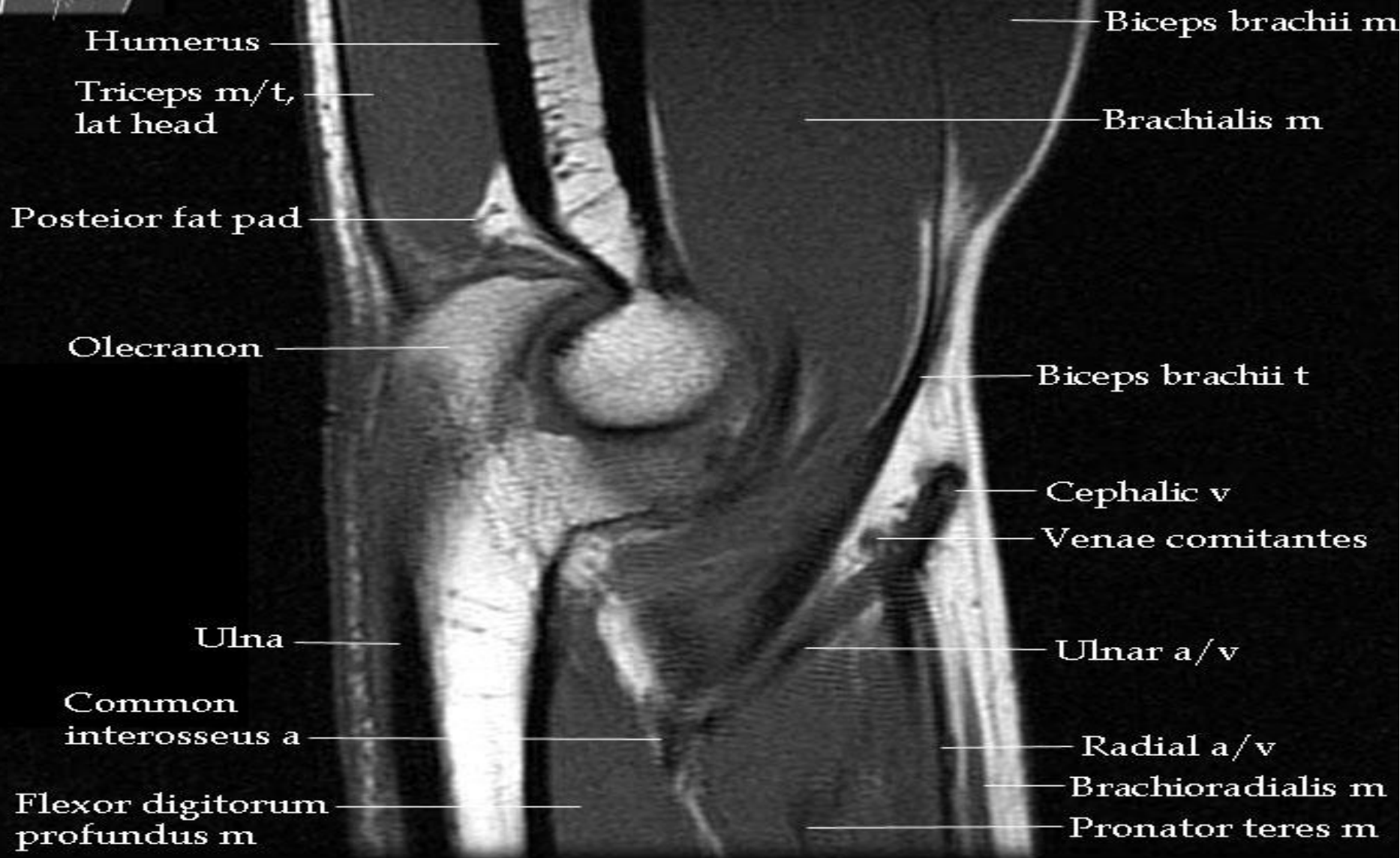

MRI



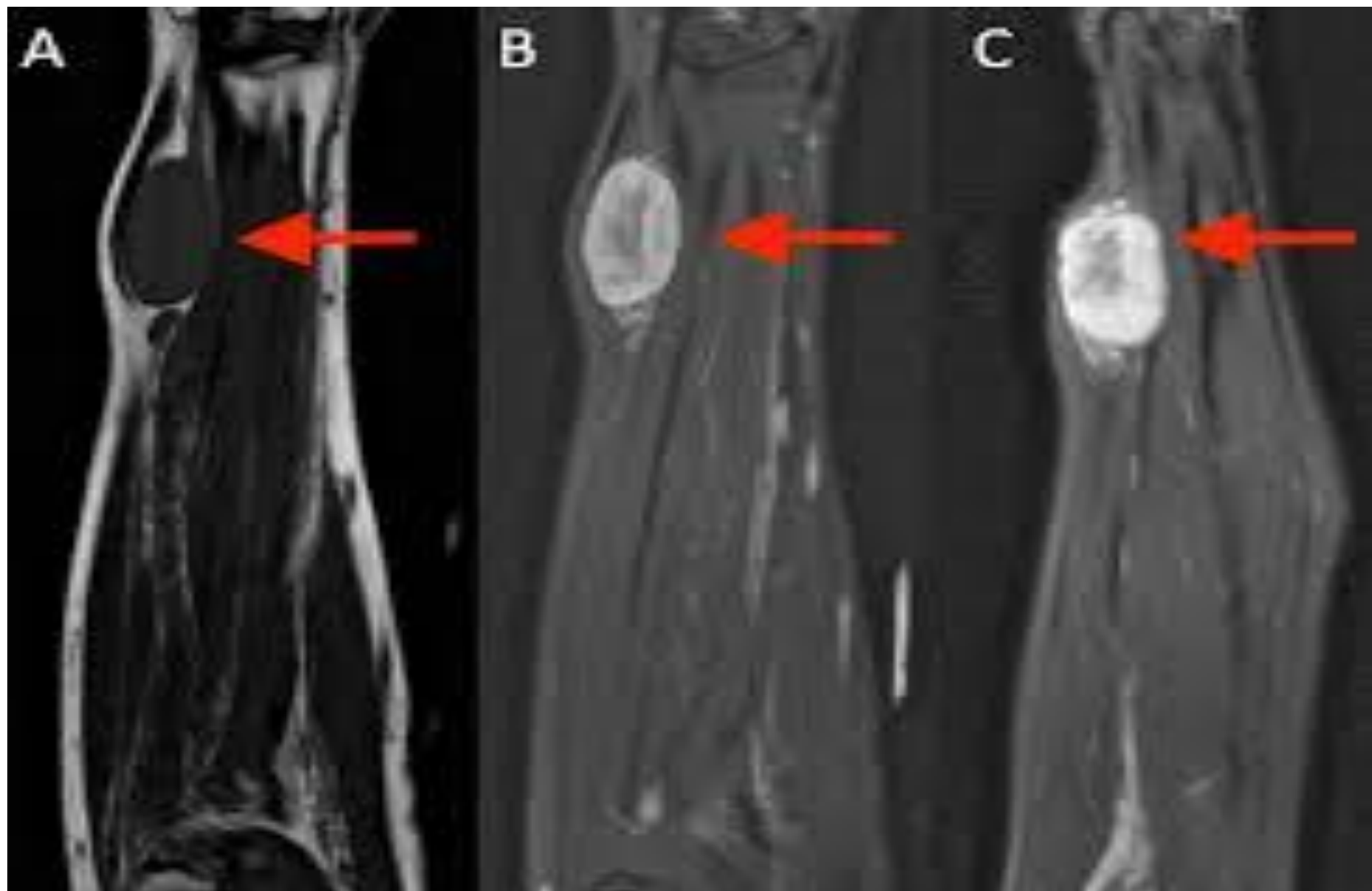

MRA



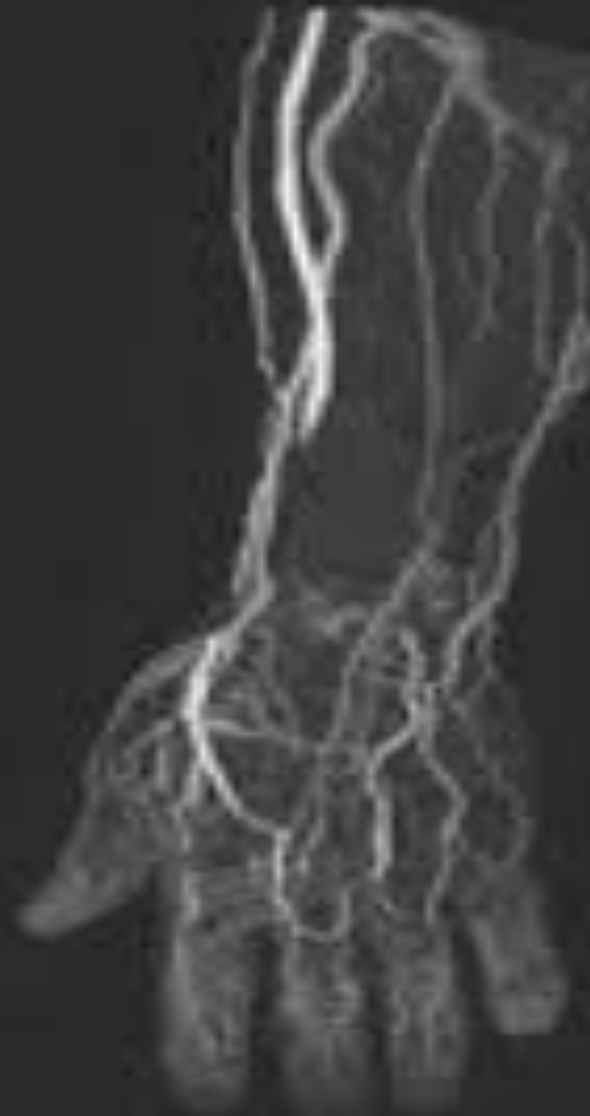

Compressed 8:1
TM: 53:50:73