# Facial Bone

By

Muneer jawad MS.c RT 2 practical



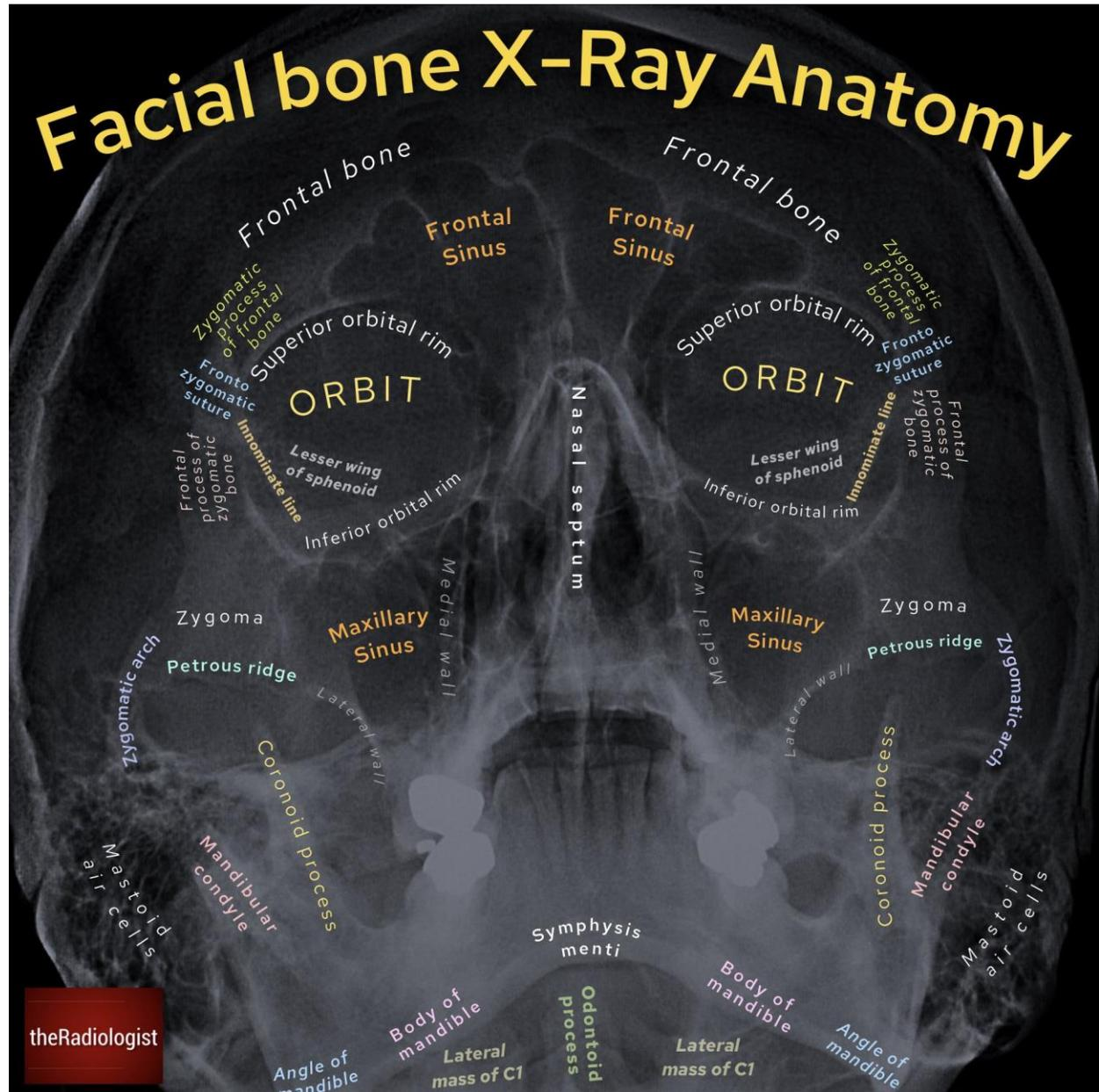

## Facial Bones - PA Caldwell



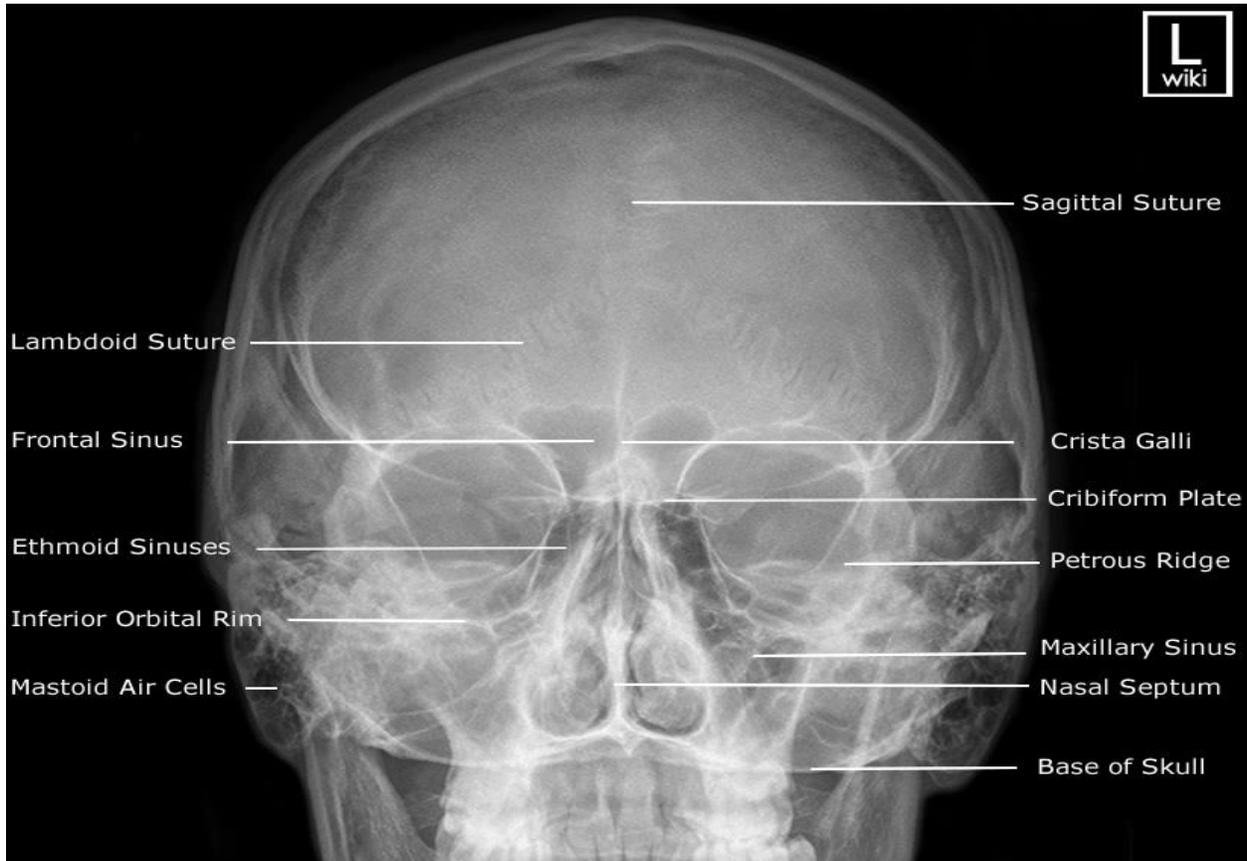

## Facial Bones - Occipito Mental (OM) (Waters)



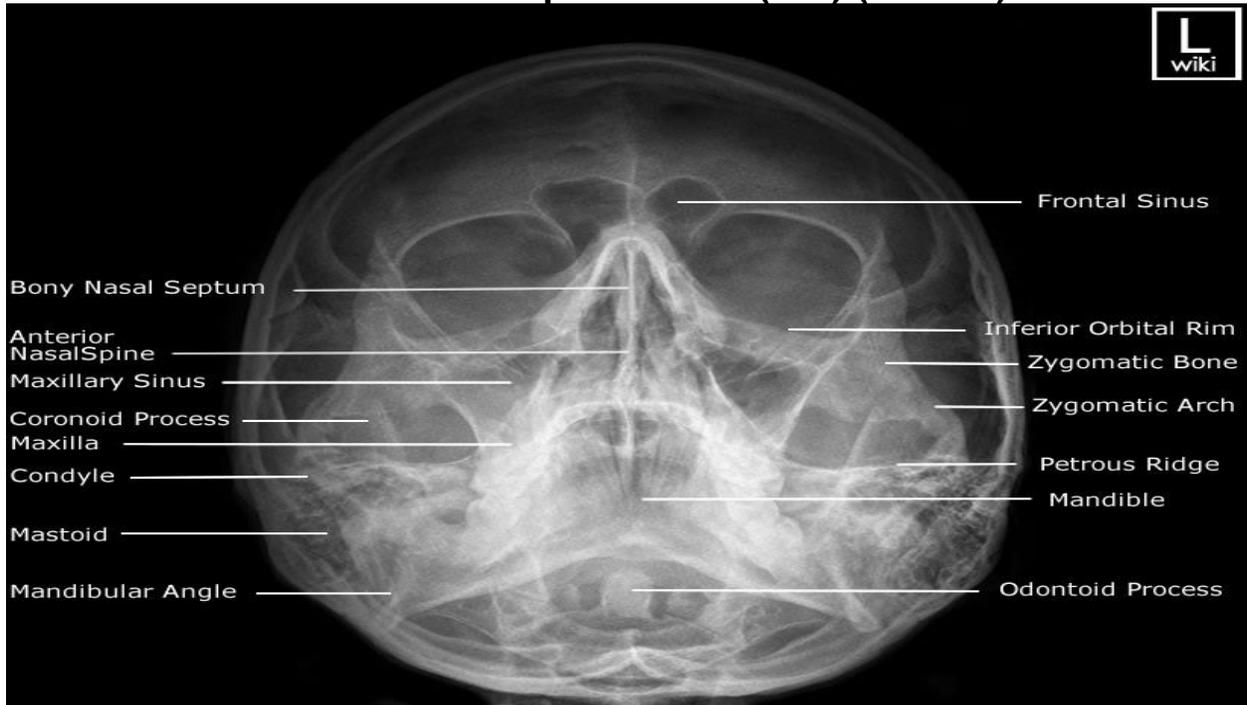

## Facial Bones - Occipito Mental 30° (OM30) View



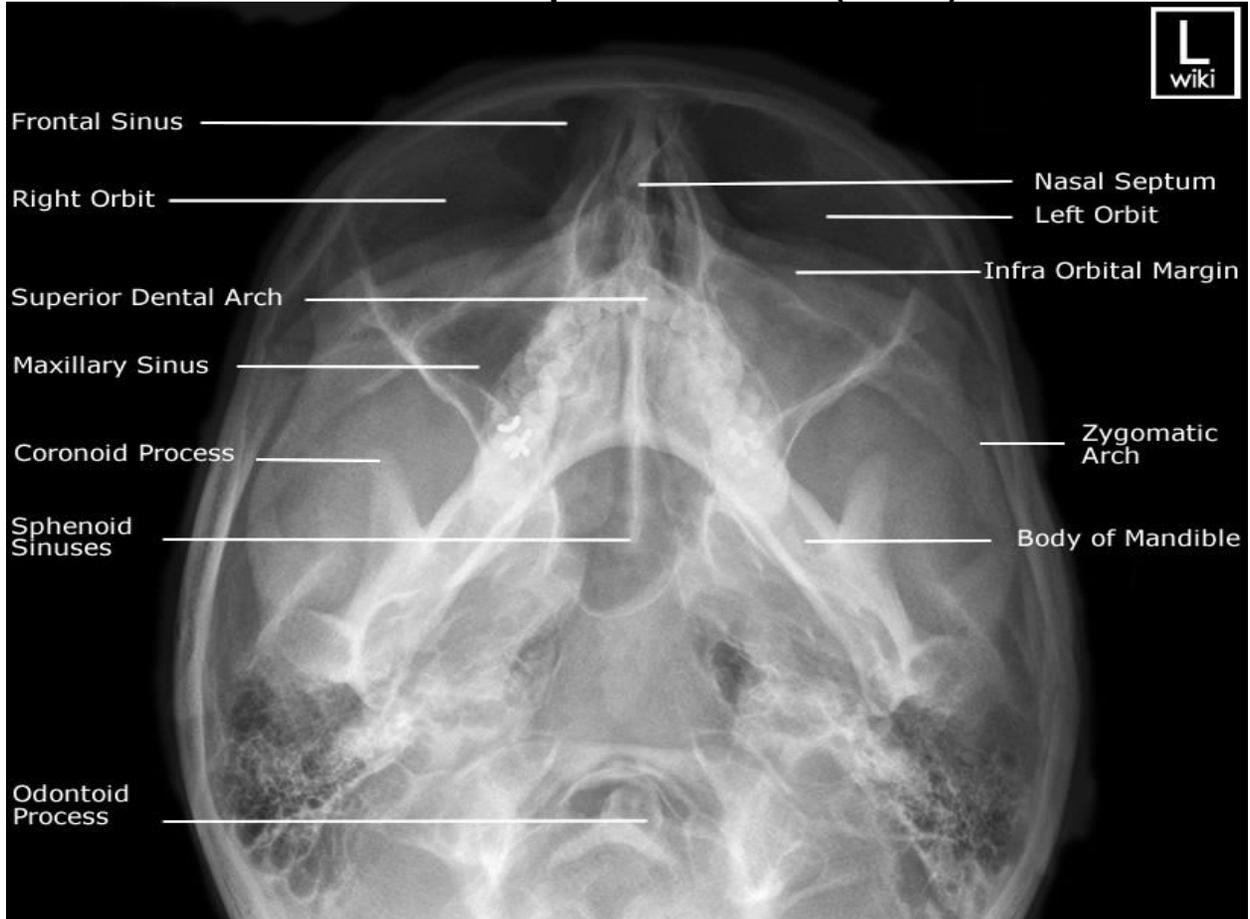

## Facial Bones - Lateral View



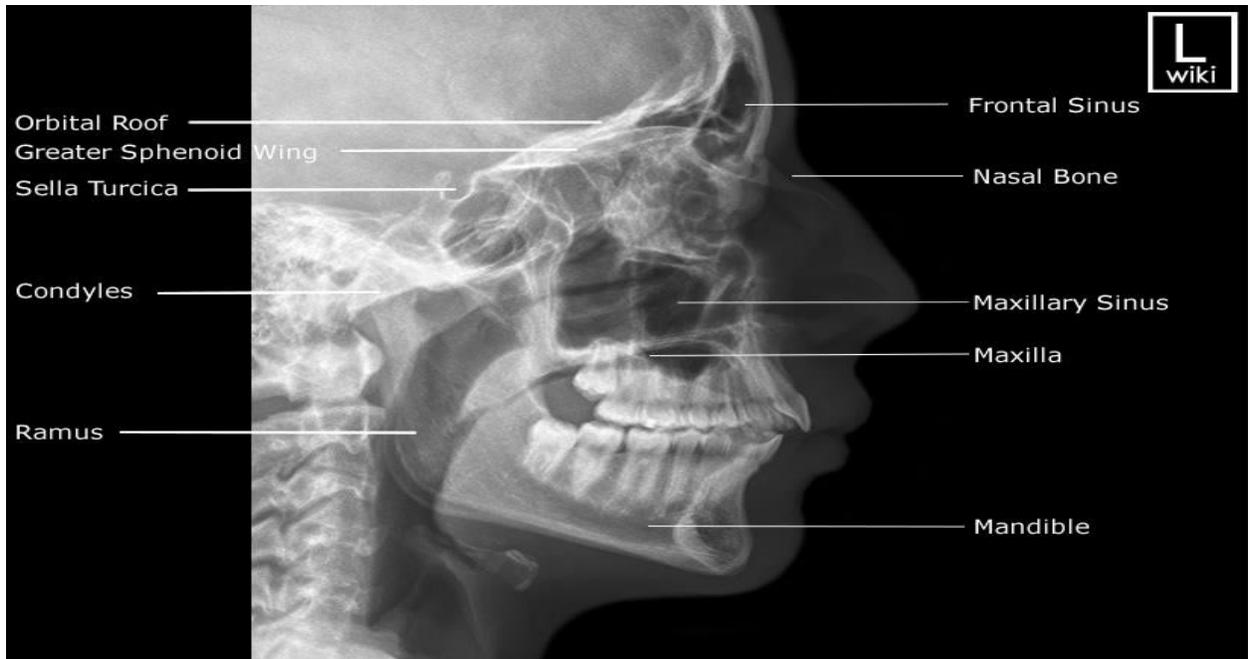

## Submentoverteax (SMV)

Mandibular Symphysis



Zygomatic Bone

Zygomatic Arch

Temporal Bone

